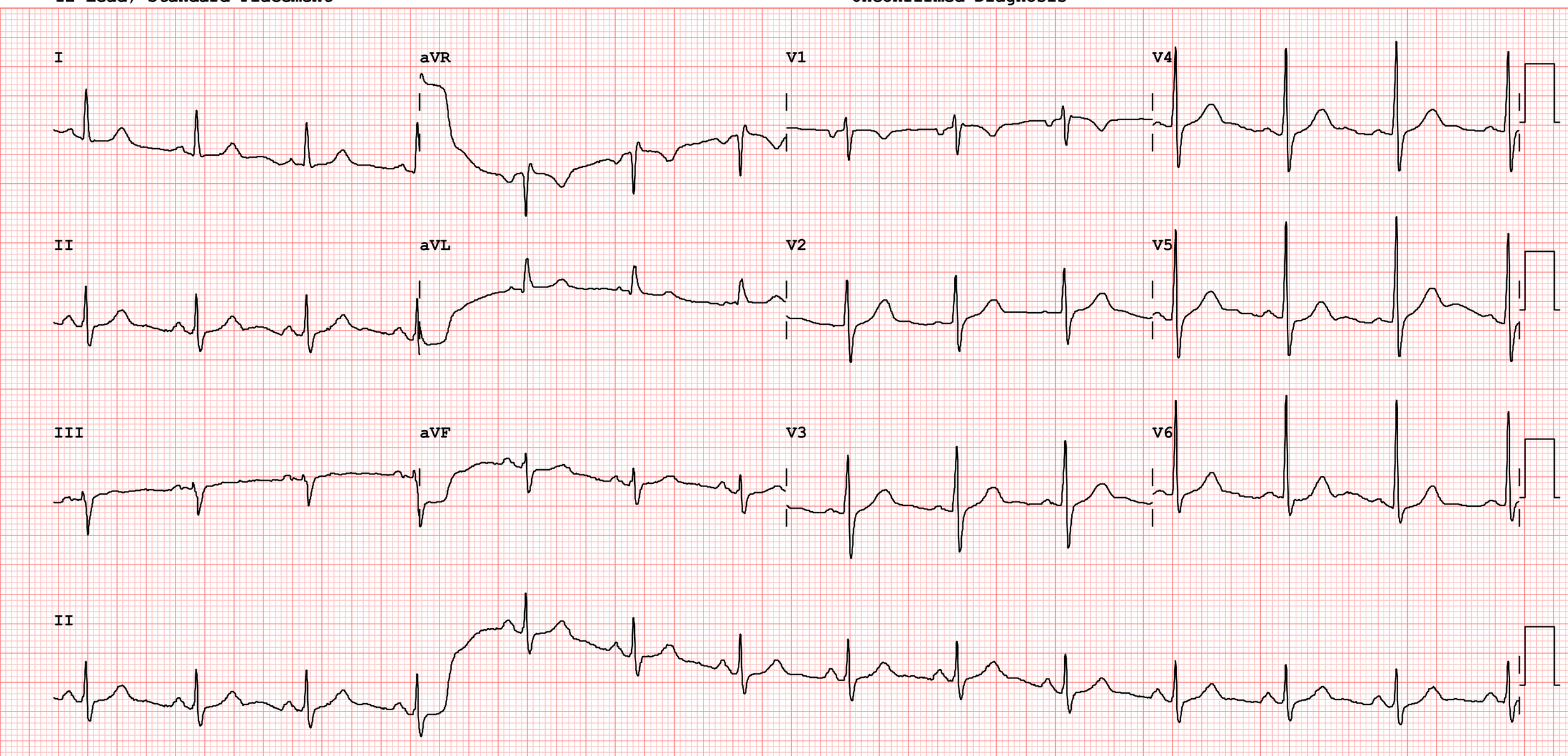
ADHUNURI MALLAIAH 21/09/2020 14:34:53

56 Years Male SRINIVASA HEART CENTRE,HNK,WGL.

Rate	81	. SINUS RHYTHM	normal P axis, V-rate 50- 99
RR	741	. PROBABLE LEFT ATRIAL ENLARGEMENT	P >50mS, <-0.10mV V1
PR	142	. BORDERLINE LEFT AXIS DEVIATION	QRS axis (-15,-29)
QRSD	96	. BASELINE WANDER IN LEAD(S) I,II,III,aVR,aVL,aVF,V2,V4	
QT	380		
QTcB	441		
QTcF	420		
--AXIS--			
P	56		
QRS	-23		
T	40		

- BORDERLINE ECG -

12 Lead; Standard Placement Unconfirmed Diagnosis



Device: Speed: 25 mm/sec Limb: 10 mm/mV Chest: 10.0 mm/mV F 60~ 0.15-150 Hz 100B CL P?